



Gallstone Ileus - A Rare Cause of Acute Small Bowel Obstruction in an Elderly Female, a Clinical Case Report

P. J. Sai Gautham*, A. Suganth, S. Thirunavukkarasu and S. Haran Srinivasan

Department of General Surgery, Government Medical College, Omandurar Government Estate, Chennai – 600002, Tamil Nadu, India; pjsaigautham7@gmail.com

Abstract

Gallstone ileus is a rare condition occurring in around 0.3 to 0.5 % of patients with cholecystitis. It contributes to less than 1% causes for intestinal obstruction. It occurs in a long-standing case of cholelithiasis due to the formation of a bilio-enteric fistula. It is usually impacted in the terminal ileum, where it produces acute intestinal obstruction, characterised by Rigler's triad. In certain special situations, gallstone may get impacted in duodenum to give rise to the Bouveret Syndrome. Treatment entails mainly emergency treatment for relieving small bowel obstruction. While the definitive management of bilio-enteric fistula is undertaken at a later date once the general conditions of the patient have been improved and appropriate imaging studies are done to localise the site of bilio-enteric fistula.

Keywords: Bilio-Enteric Fistula, Bouveret Syndrome, Gallstone Ileus, Intestinal Obstruction, Rigler's Triad

1. Introduction

Gallstone ileus is a rare complication of gallstone disease, as a result of impaction of one or more gallstones inside the lumen of the narrowest parts of Gastro-intestinal tract. It is most commonly seen in elderly and in women. Recurrent attacks of Calculous Cholecystitis leads to adhesions between Gall Bladder and adjacent bowel (most commonly in the first part of Duodenum 'D1'). As there is a huge calculi, it may compress the GB against Duodenum and causes pressure effects and fistulises into the Duodenum resulting in a Cholecysto-enteric fistula, which is wide enough to permit passage of a large GB calculus. This calculi then gets impacted at the narrowest portion of Small Bowel, causing Mechanical intraluminal small bowel obstruction. Majority of the smaller gallstones may pass through the intestinal lumen asymptotically. Only the gallstones that are more than 2 to 5 cm are impacted in the small intestine just before its termination in the ileo-caecal

valve. There is often a delay in presentation because of the so called 'tumbling phenomenon'. The degree of symptom depends on the level of impaction. And hence there is a long clinical course which is most of the times, indolent. Stones less than 2 cm may pass without causing any obstruction and hence are less symptomatic. Bouveret Syndrome is a rare form of Gallstone ileus that causes gastric outlet obstruction due to a 'cholecysto-duodenal fistula'. Patient presents with feature of gastric outlet obstruction like vomiting and CT may reveal the finding. Rigler's triad is the Classical Radiographic sign seen in Gallstone ileus, which has pneumobilia, small bowel obstruction and a calcified mass in the right iliac fossa (representing the impacted gallstone). In a patient presenting with ileus or small bowel obstruction, if the general condition of the patient is poor or if there are dense adhesions between the gall bladder and the duodenum and if the cholecysto-enteric fistula cannot be identified, there must not be any attempt made to dissect further

*Author for correspondence

and remove the fistula as it may cause injury to the Common Bile Duct or the Common Hepatic Duct. The Small Bowel obstruction is relieved by an enterotomy proximal to the obstruction, and the stone is milked out via the enterotomy. Enterotomy will be closed and thorough peritoneal lavage is given after which abdomen will be closed in layers with an abdominal drain. Later, once the general condition of the patient improves, a CECT or an MRCP will be obtained, and the site of cholecysto-enteric fistula is determined and definitive surgery is planned later.

2. Aim and Objectives

To report a rare case of gallstone ileus in a 70 years old female and its surgical management.

3. Review of Literature

Similar case reports from various journals were collected and reviewed for the management of gallstone ileus. Gallstone ileus is one of the rare complications of cholelithiasis. It often occurs following an episode of acute cholecystitis¹. The first case of gallstone ileus was observed and described by Thomas Bartholin in a

patient during autopsy in 1654. Gallstone develops in 0.3% 0.5% of patients with cholelithiasis. It accounts for less than 0.1% of all mechanical small bowel obstructions and 1-4 % of non-strangulating mechanical small bowel obstructions. It has a higher prevalence among the elderly and females, accounting for over 25% of non-strangulated mechanical small bowel obstruction in those over 65 years of age, though it can rarely occur in young adults². The female predominance is because of the fact that gallstone diseases are about 4 times more prevalent among women. Despite medical advancements, the mortality rate for gallstone ileus remains high, ranging from 12-27 %. This high mortality rate is partly due to delayed diagnosis caused by non-specific symptoms and high misdiagnosis rates. 'Ileus' in Gallstone ileus is a misnomer as this condition is not a functional obstruction, rather a condition of mechanical obstruction. Gallstone ileus commonly occurs in chronic cholecystitis where, adhesions form between gallbladder and intestine. The pressure effect and inflammation caused by the impacting gallstone leads to formation of cholecysto-enteric fistula.

Less commonly, the gallstone enters the intestine via dilated ampulla of Vater. There have been cases of gallstone ileus following endoscopic sphincterotomy, following laparoscopic cholecystectomy. Most frequently, fistula formation involves duodenum due to its proximity. But there are reports of fistula involving stomach, small bowel, colon. Bouveret syndrome is a rare form of gallstone ileus characterized by gastric outlet obstruction³ secondary to impaction

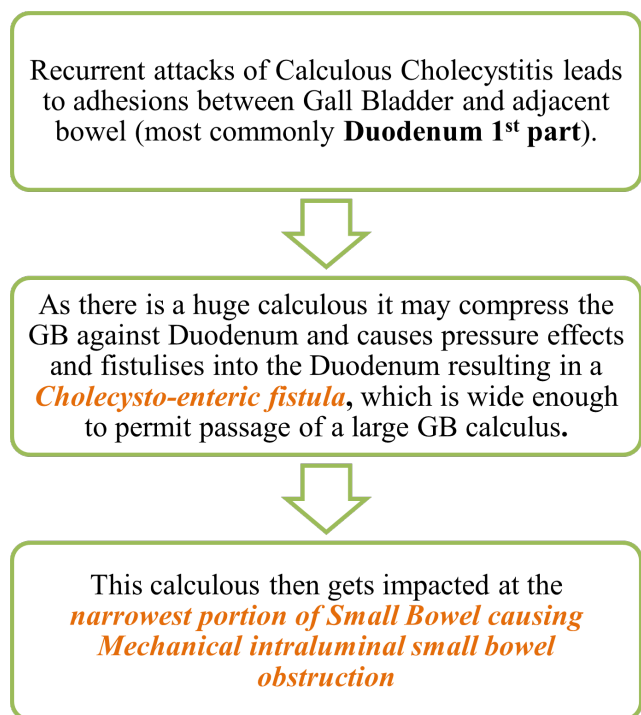

Figure 1. Pathogenesis of Gallstone Ileus.

Table 1. Modified Csendes *et al.*, classification system⁴

Type	Description
I	Extrinsic compression of Common Bile Duct by an impacted gallstone.
II	Cholecysto-biliary fistula secondary to an eroded gallstone involving one-third of the circumference of Common Bile Duct
III	Cholecysto-biliary fistula involving two-thirds of the circumference of Common Bile Duct
IV	Cholecysto-biliary fistula involving the whole circumference of Common Bile Duct
V	Cholecysto-enteric fistula
V(a)	Without gallstone ileus
V(b)	With gallstone ileus

of duodenum of pylorus by large gall stone. Gallstone ileus can also occur as a part of Mirizzi syndrome (stage Vb according to modified Csendes et al classification⁴).

If the gallstone enters the duodenum, the most common site of obstruction will be the terminal ileum and ileo-caecal valve due to its relatively narrow lumen and less active peristalsis. Usually stones less than 2.5cm are passed spontaneously via the GI tract uneventfully whereas stones more than 5cm are likely to be impacted⁵. The largest gallstone, causing intestinal obstruction, measuring 17.7 cm in the largest diameter, was removed from the transverse colon. Rarely, there have been cases of resolution of gallstone ileus with spontaneous evacuation of gallstones. Clinical signs and symptoms of gallstone ileus are often nonspecific. Nausea, vomiting, crampy abdominal pain and variable distension are commonly present. Symptoms can be intermittent due to tumbling phenomenon which can lead to delay in diagnosis. USG can be used to demonstrate stones, fistulas but difficulties in locating the stones and bowel distortions makes the diagnosis via USG limited. Plain abdominal radiograph can show classical 4 signs namely partial or complete intestinal obstruction, pneumobilia, aberrantly located gallstone, and change in location of the previously identified stone on serial films of which the first 3 signs constitute Rigler's triad⁹. Balthazar et al later described a fifth sign, which consists of two air fluid levels in the right upper quadrant on abdominal radiograph⁶, but this sign is only seen in approximately 24% of patients at the time of admission. Study shows that the diagnosis of gallstone ileus is increased to 74% by combining plain abdominal radiograph with USG⁷. CT is stated to be superior to abdominal radiograph in diagnosing gallstone ileus with a sensitivity of 93%. Magnetic Resonance Cholangiopancreatography (MRCP), and Esophagogastroduodenoscopy (EGD) can be done in case of uncertainty after CT scanning. In our study we used abdominal radiographs and CT abdomen to diagnose the case of gallstone ileus.

4. Materials and Methods

Place – Government Medical College, Omandurar Government Estate. Specific imaging was done preoperatively after stabilising the patient. Adequate

surgical management was performed promptly. Proper informed consent was attained from the patient.

5. Results

In our case report, the patient was diagnosed to have gallstone ileus, which was surgically removed via an enterotomy, and adequate resuscitation was done. Patient gradually recovered from ailment and was discharged with proper follow-up advice.

6. Discussion

A 70 years old woman came with clinical features suggestive of acute small bowel obstruction and with hypotension shock. After adequate fluid resuscitation protocols, patient improved in her haemodynamic condition. A CT scan of the abdomen was taken, which revealed small bowel dilation with a transition point in the distal ileum, pneumobilia, and a calcified foci in the RIF (Figure 2).

Patient was promptly taken up for an emergency laparotomy, and the following findings were noted – Dilated small bowel (both jejunum and ileum), hard intraluminal mass lesion in the terminal ileum 3 to 5 cm proximal to the Ileo-caecal junction (Figure 3(a)). Liver under-surface revealed dense adhesions between duodenum and the supposed site of gallbladder. An enterotomy (Figure 3(b)) was performed proximal to the site of gallstone impaction, and the gallstone was milked via the enterotomy (Figure 3(c)), which was later closed in single layers (Figure 3(d)). No attempt was made to explore the bilio-enteric communication due to the dense adhesions and to avoid inadvertent injury to the biliary tree.

Abdomen closed in layers with a drain *In-situ*. Patient was shifted to the ICU and postoperative period was uneventful. Patient was gradually started on oral feeds and discharged on the 10th postoperative day.

7. Summary and Conclusion

Acute small bowel obstruction via gallstone is a very rare presentation of gallstone disease that is almost always due to a bilio-enteric fistula or a cholecysto-enteric fistula. Prompt identification and treatment are necessary to prevent complications like perforation,

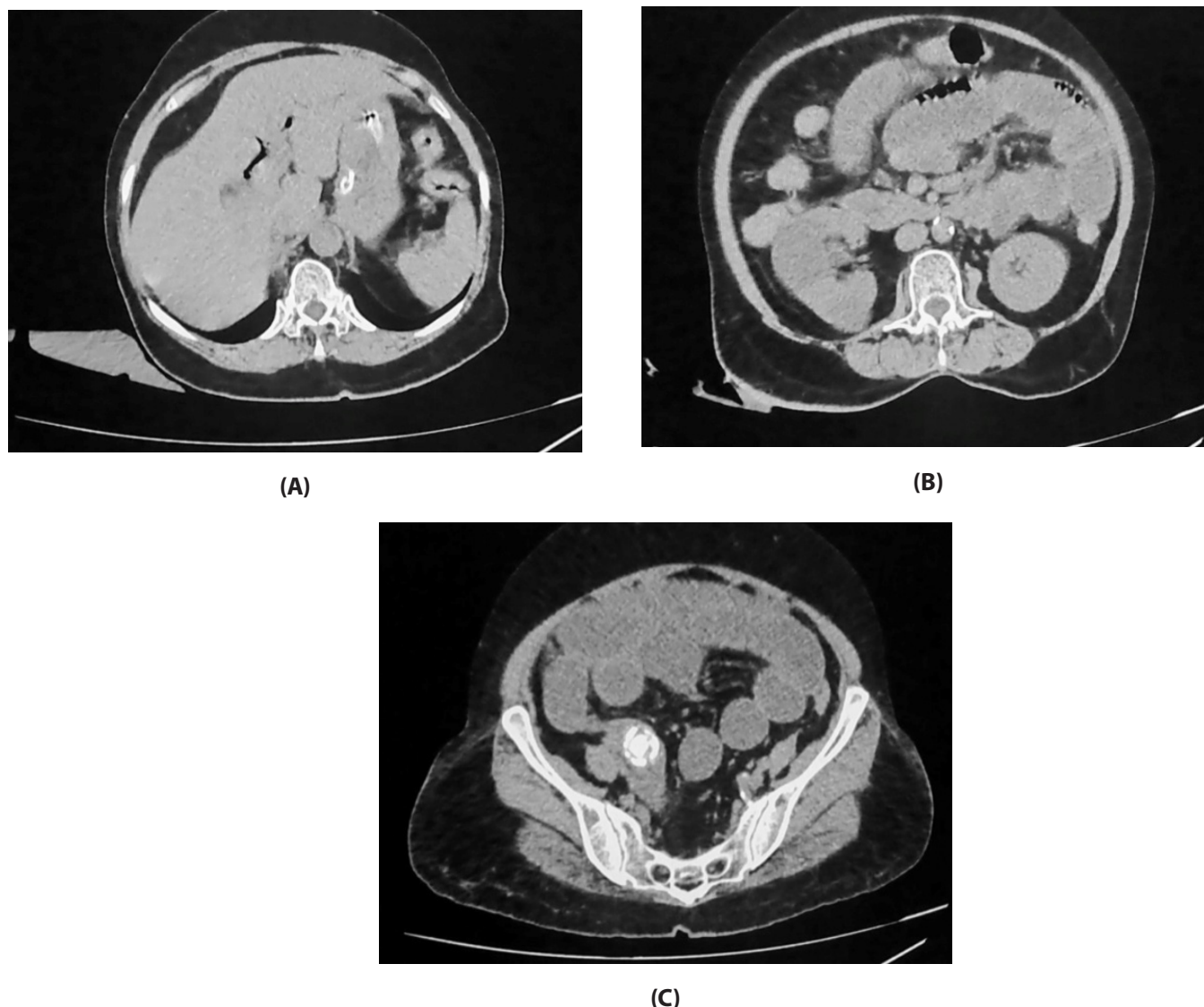

Figure 2. Showing Rigler's triad for a case of Gallstone ileus in a 70 years old female. **(a)** showing pneumobilia in right and left intra-hepatic ducts. **(b)** Dilated bowel loops of small bowel obstruction. **(c)** Calcified foci seen in the RIF at the region of the Terminal ileum, which is the most common location for gallstone impaction.

biliary peritonitis, etc. Surgical management can be done in a two staged procedure where initially the small bowel obstruction is relieved and later, once patient's general condition improves, proper imaging has to be done to reveal the bilio-enteric fistula, which can then be excised surgically^{8,9}.

8. References

1. Dai XZ, Li GQ, Zhang F, Wang XH, Zhang CY. Gallstone ileus: case report and literature review. *World J Gastroenterol*. 2013; 19(33):5586-9. <https://doi.org/10.3748/wjg.v19.i33.5586> PMID:24023505 PMCID:PMC3761115.
2. Muñoz-Leija MA, Alemán-Jiménez MC, Quiroga-Garza A, Elizondo-Omaña RE, Guzmán-López S. Gallstone Ileus in a Young Patient: A Clinical Case Report and Literature Review. *Cureus*. 2023; 15(1):e33291. <https://doi.org/10.7759/cureus.33291> PMID: 36741614; PMCID: PMC9894643.
3. Holl J, Sackmann M, Hoffmann R, Schüssler P, Sauerbruch T, Jüngst D, Paumgartner G. Shock-wave therapy of gastric outlet syndrome caused by a gallstone. *Gastroenterology*. 1989; 97(2):472-4. [https://doi.org/10.1016/0016-5085\(89\)90086-3](https://doi.org/10.1016/0016-5085(89)90086-3) PMID:2744360.
4. Csendes A, Díaz JC, Burdiles P, Maluenda F, Nava O. Mirizzi syndrome and cholecystobiliary fistula: a unifying classification. *Br J Surg*. 1989; 76(11):1139-43. <https://doi.org/10.1002/bjs.1800761110> PMID:2597969.



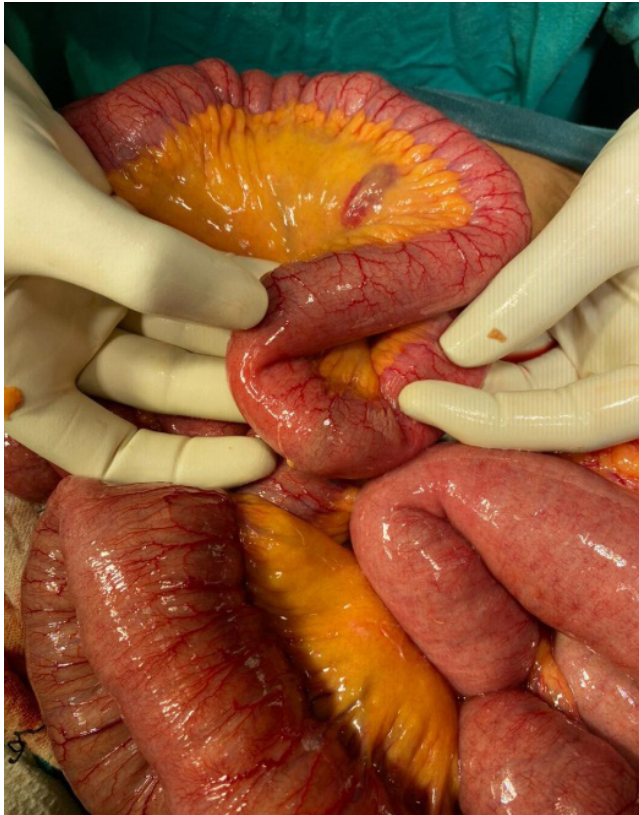

(A)



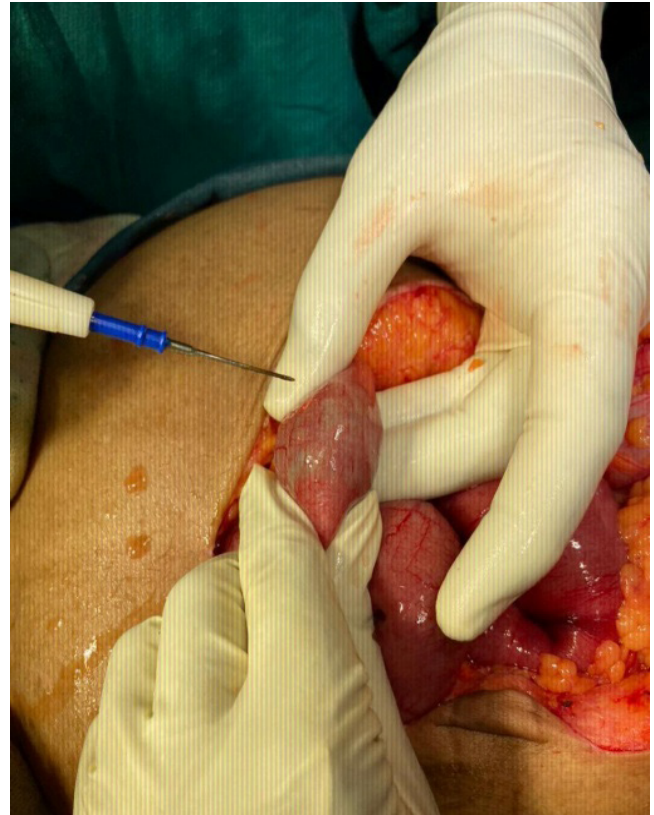

(B)



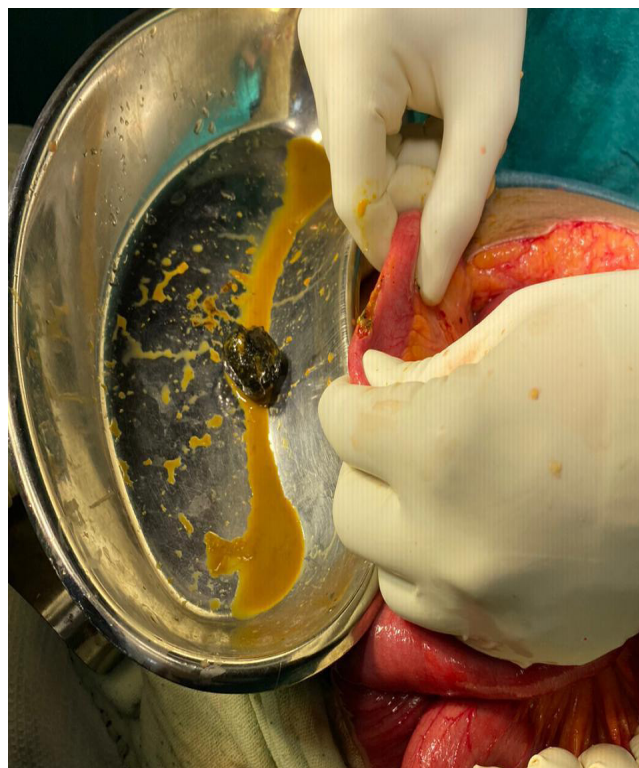

(C)



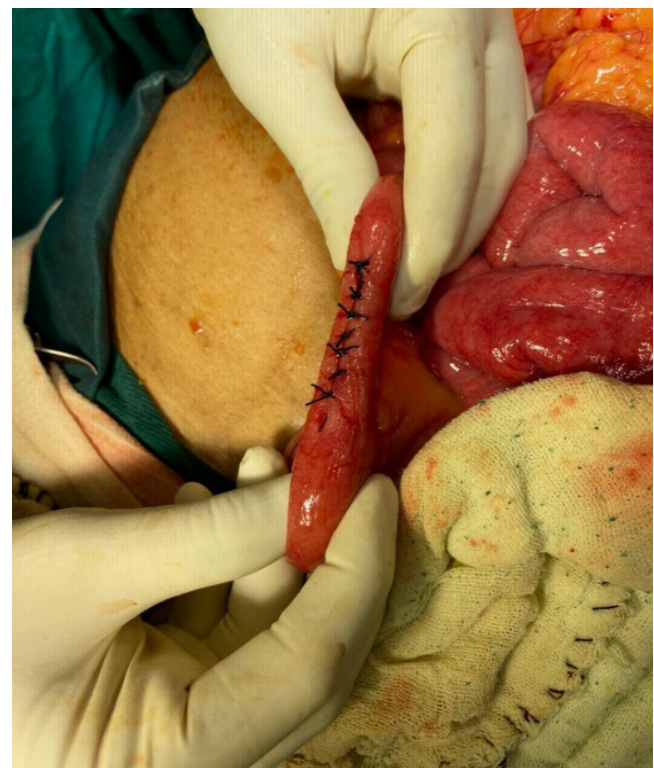

(D)

Figure 3. Showing the operative steps of a gallstone ileus.

5. Nuño-Guzmán CM, Marín-Contreras ME, Figueroa-Sánchez M, Corona JL. Gallstone ileus, clinical presentation, diagnostic and treatment approach. *World J Gastrointest Surg.* 2016; 8(1):65-76. <https://doi.org/10.4240/wjgs.v8.i1.65> PMID:26843914 PMCID:PMC4724589.
6. Balthazar EJ, Schechter LS. Air in gallbladder: A frequent finding in gallstone ileus. *AJR Am J Roentgenol.* 1978; 131(2): 219-22. <https://doi.org/10.2214/ajr.131.2.219> PMID:97997
7. Saurabh S, Camerota A, Zavotsky J. Gallstone ileus: Diagnostic and therapeutic dilemma. *International Journal of Case Reports and Images.* 2011; 2(12):1. <https://doi.org/10.5348/ijcri-2011-12-71-CS-1>
8. O'Connell PR, McCaskie AW, Sayers RD. The gallbladder and bile ducts. In *CRC Press eBooks*; 2022. p. 1232-1259. <https://doi.org/10.1201/9781003106852-82>
9. Radkani P, Hawksworth J, Fishbein T. Biliary system. In: Townsend CM, R. Beauchamp D, Evers BM, Mattox KL, editors. *Sabiston Textbook of Surgery.* 21st ed. Elsevier; 2022. chap 55.
10. Beji H, Chtourou MF, Zribi S, Laamiri G, Bouassida M, Touinsi H. Gallstone ileus: A case report and review of the literature. *Int J Surg Case Rep.* 2023; 106:108221. <https://doi.org/10.1016/j.ijscr.2023.108221> PMID:37075501 PMCID:PMC10201841.
11. Chuah JS, Tan JH, Khairudin KB, Ling LLL, Mat TNBT. Case series of gallstone ileus with one- or two-stage surgery. *Ann Hepatobiliary Pancreat Surg.* 2022; 26(2):199-203. <https://doi.org/10.14701/ahbps.21-139> PMID:35272270 PMCID:PMC9136425.
12. Inukai K, Tsuji E, Takashima N, Yamamoto M. Laparoscopic two-stage procedure for gallstone ileus. *J Minimal Access Surg.* 2019; 15(2):164-6. https://doi.org/10.4103/jmas.JMAS_88_18 PMID:29974881 PMCID:PMC6438077
13. Hansen W, Kimmie MF, Anjum U, Bulbulia A. Gallstone Ileus Presenting as Small Bowel Obstruction: A Surgical Case Report. *Cureus.* 2025; 17(7):e88558. <https://doi.org/10.7759/cureus.88558> PMID: 40861671; PMCID:PMC12370545.